## Is It Malaria?

Blood Borne Parasites  
That Cause Malaria  
Disease



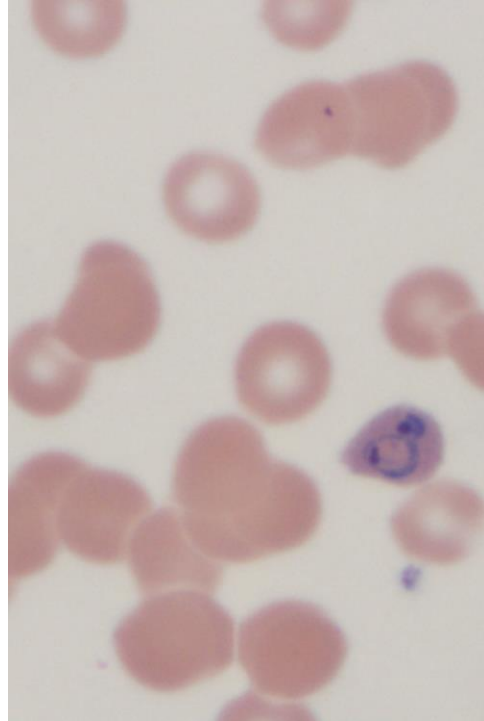

1

## Malaria

- 300-500 million cases per year worldwide
  - According to WHO 229 million cases occurred in 2019 and is attributed to 409,000 deaths.
  - Heaviest burdened region occurs in African
    - Children accounted for 78 % of all deaths
    - 90 % of all malaria deaths were seen in children under 5 years of age
- Half of the world's population lives in endemic areas



2

## Malaria

- Approximately 1500-2000 cases reported every year in the United States
  - Majority are imported
  - Almost all in recent travelers
  - Local transmission cases (rare)
  - Blood transfusion cases (rare)
  - Malaria causes 2 million deaths a year (mostly in Africa)
- 90-95% travelers will not become ill until they return home
- 85% develop symptomatic disease within 30 days of return



3

## Geographic Distribution (CDC 2020)



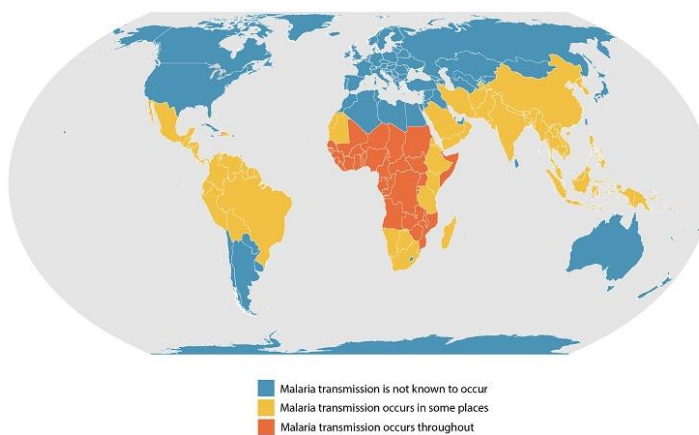

This map shows an approximation of the parts of the world where malaria transmission occurs.



4

## Concerns In Delay of Diagnosis

- 59% of malaria cases misdiagnosed
  - in nonendemic North American settings
- Average turnaround time from order to diagnosis ~2.5 days
- Estimated 80% of deaths preventable
  - Significant portion due to diagnostic delay or error

## Concerns In Delay of Diagnosis

Pregnant women have increased susceptibility to *P. falciparum*

- Highest susceptibility during 2<sup>nd</sup> and 3<sup>rd</sup> Trimester
- Early postpartum
- Severe complications

Possible mechanisms

- Sequestration of parasites in the placenta
- Depression of selected components of the immune system

## Concerns In Pathology

- *P. vivax* and *P. ovale* can develop dormant liver stages that can reactivate after asymptomatic intervals of up to 2 (*P. vivax*) and 4 years (*P. ovale*)
- An experienced laboratory technician or pathologist can distinguish between *P. falciparum*, *P. vivax*, *P. malariae*, and *P. ovale* based on the appearance of infected red blood cells and the parasites

## Concerns In Pathology

- *P. knowlesi* can resemble either *P. falciparum* or *P. malariae* microscopically
- Two antimalarial drugs are derived from plants known to have medicinal value for centuries:
  - Artemisinin from the *Qinghaosu* plant (4<sup>th</sup> century China)
  - Quinine from the *Cinchona* tree (South America, 17<sup>th</sup> century)

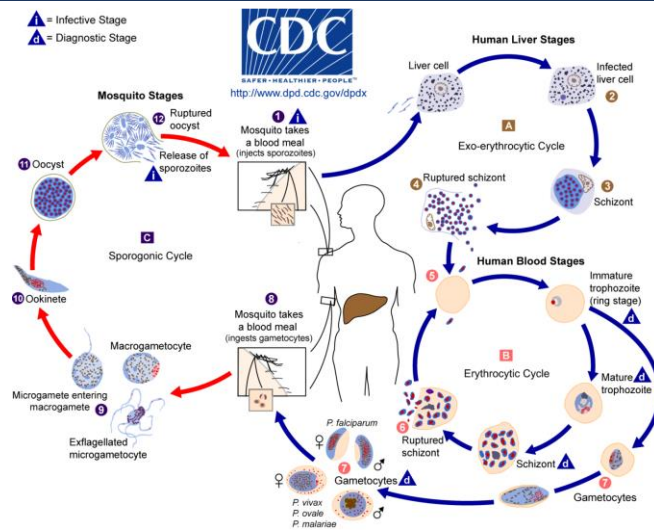

## Malaria life cycle

- Gametocytes are a dead end in the human life cycle
  - Sexual reproduction occurs in the mosquito only
- Factors that affect development of Malaria parasites in mosquitos
  - Ambient temperature
  - Humidity

## Two Major Questions



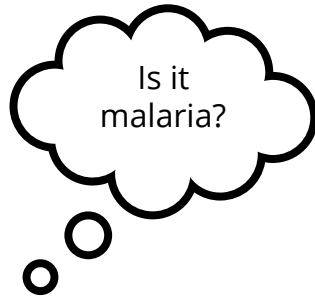

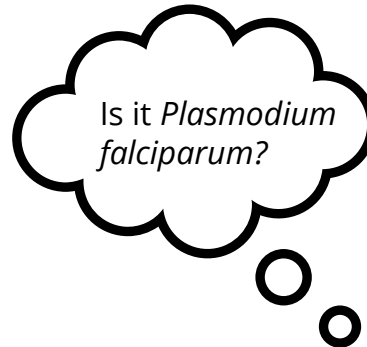

## Other General Considerations

- *P. falciparum* is potentially fatal
- *P. vivax* and *P. ovale* can sequester in Liver cells and require additional treatment to help prevent relapses
- *P. malariae* can clear spontaneously, or there may be recrudescence or a series of recrudescences over many years
- *Plasmodium* species are fairly vector dependent

## Clinical Features

- Incubation period is approximately 14 days before symptoms will first appear (prepatent phase)
- Symptoms usually begins with chills, followed by fever (fevers are caused by the schizont ruptures) ending with a stage of sweating (caused by the release of merozoites)
- Cycles occur periodically



13

## Malaria Cycles

- *P. falciparum*: Malignant tertian—indefinite but frequent (~48 hours)
- *P. vivax*: Benign tertian—48 hours
- *P. malariae*: Benign Quartan—72hours \* the laid-back species of the malaria world
- *P. ovale* : usually less severe and tends to relapse less frequently
- *P. knowlesi*: regular 24-hour cycle



14

## *Plasmodium falciparum*

- Occurs anywhere malaria occurs
- Rings and/or gametocytes are usually only stages found in circulating blood
- Parasitemia can be high
  - more stages may be found in these circumstances
  - may not directly correlate peripheral blood parasitemia and severity of complications of immunologically naïve
- Invades all ages of red blood cells, number infected may exceed 50% \*



15

## *Plasmodium falciparum*

- Schizogony occurs in the spleen, liver and bone marrow rather than the circulating blood.
  - HRP antigen causes sequestration not allowing schizonts into the blood
- Ischemia due to the obstruction of blood vessels within organs produce various symptoms dependent on organ involvement
- Symptoms typically appear 8-12 days after infection
- Quantification very important in cases of high parasitemia
  - Transfusion therapy may be needed



16



## *Plasmodium falciparum*

- Causes cytoadherence associated with severe malaria
- Black Water Fever
- DIC
- Cerebral malaria is the most serious complication and a major cause of death in *P. fal* patients. It occurs in up to 10% of the *P. fal* patients
- Recrudescence and relapses are rare except in cases of treatment failure



17

## *Plasmodium falciparum* Ring forms

- Thin and delicate appearing cytoplasm
- Multiple rings may be found in RBCs (\*not exclusive to *P. fal*)
- Double chromatin dots (\*not exclusive to *P. fal*)
- Applique forms may be found (acole)

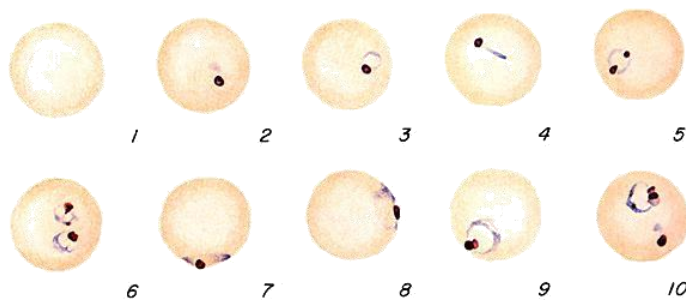

18

## *Plasmodium falciparum* Thick Film



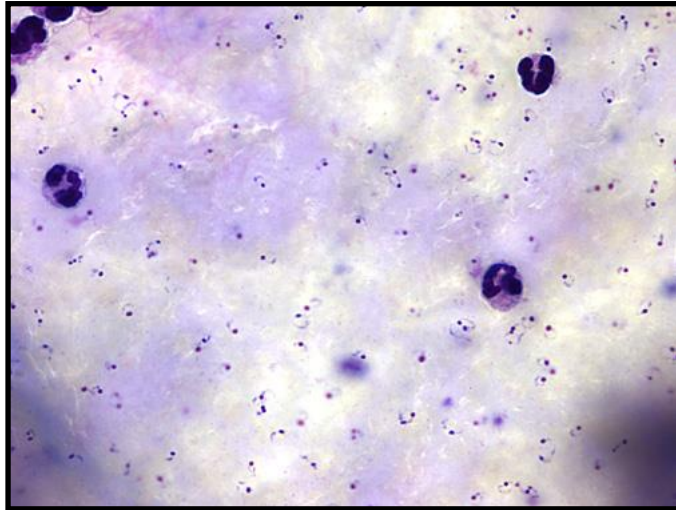

## *Plasmodium falciparum* Thin Film

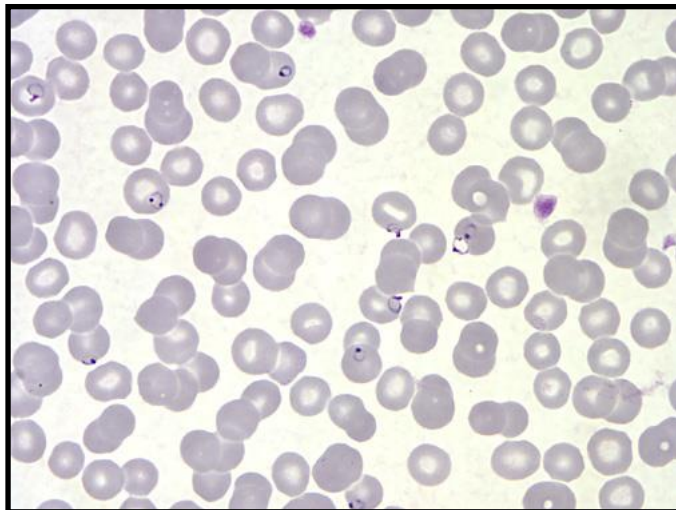

## *Plasmodium falciparum* Thin Film



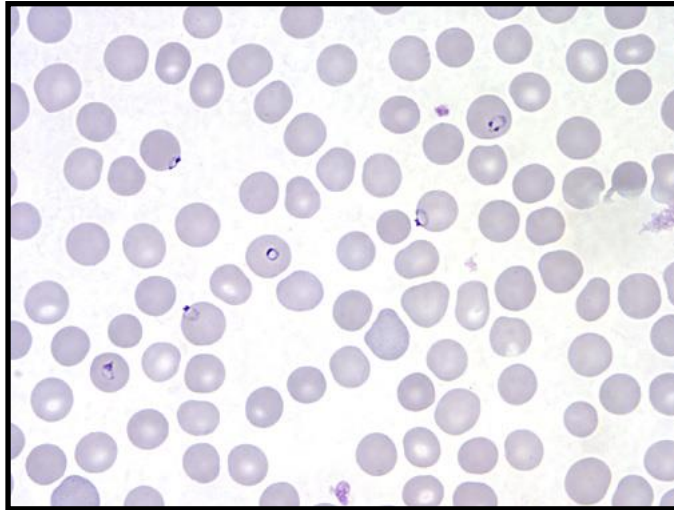

## *Plasmodium falciparum* Maurer's clefts

- Looks like chocolate chunk cookies (cytoplasmic dots)
- Usually found in finger stick preps
- Fewer and larger than the cytoplasmic stippling of *P.ovale*/*P.vivax*

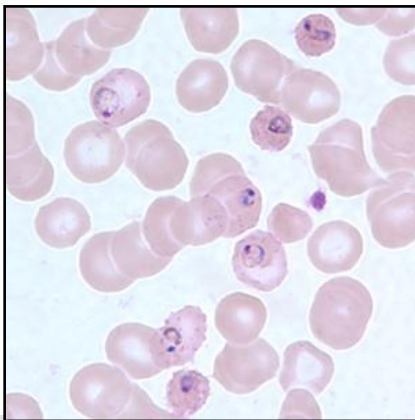

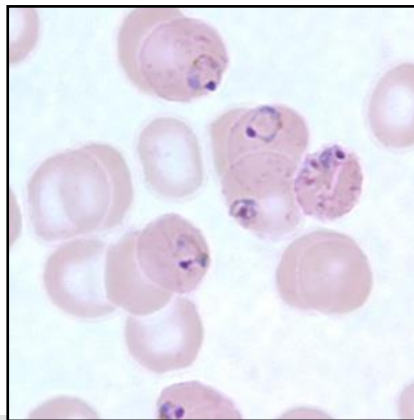

## *Plasmodium falciparum* Schizonts

- Rarely seen in blood stream of *P. falciparum* infections
- 8-24 merozoites

## *Plasmodium falciparum* Schizont

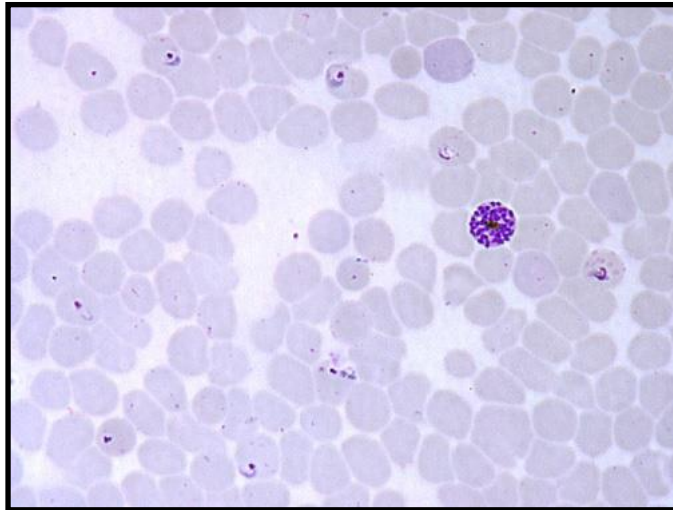

## *Plasmodium falciparum* Gametocytes

- Typically crescent shaped with pigment (banana, sausage)
- Laveran's bib-Remnants of host RBC seen during the gametocyte stage



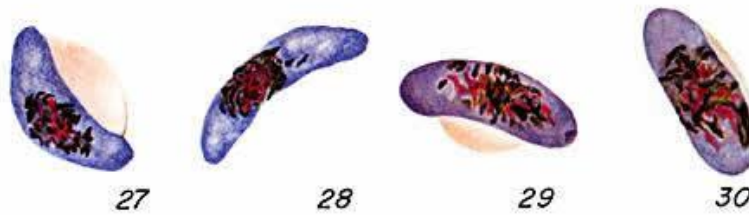

## *Plasmodium falciparum* Thick Film

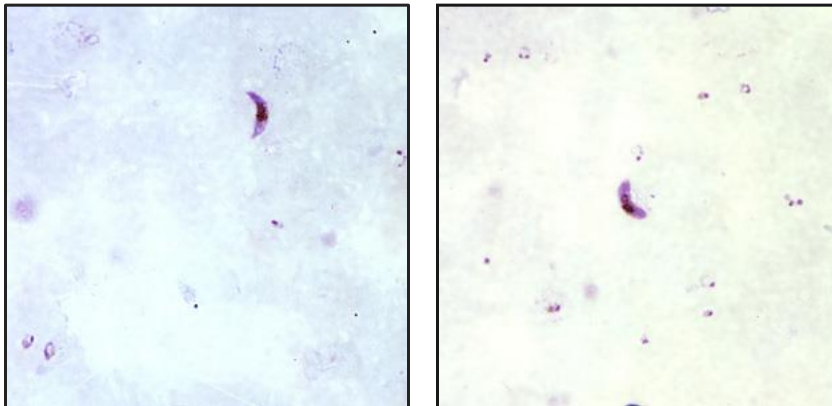

## *Plasmodium falciparum* Thin Films

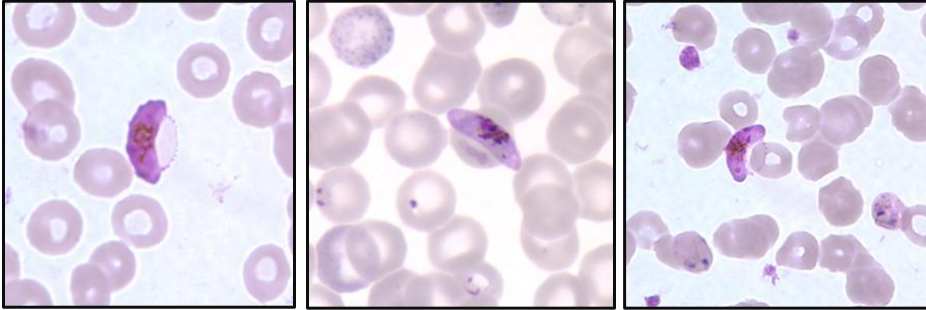

## Atypical presentation of *P. falciparum* trophozoites

- Occurs when blood smears are not made in a timely manner
- Blood at room temperature begins the sexual stages of the lifecycle



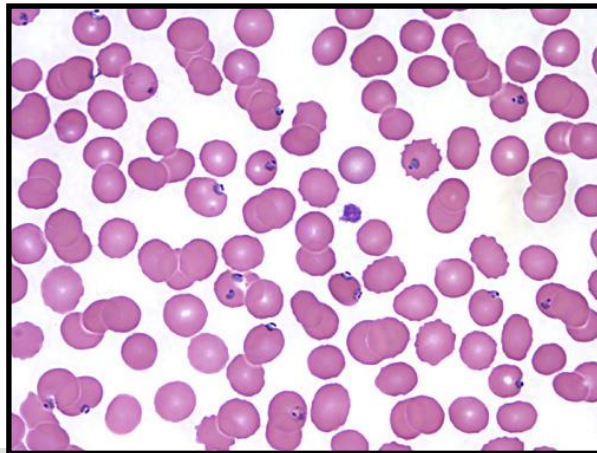

## *Plasmodium vivax*



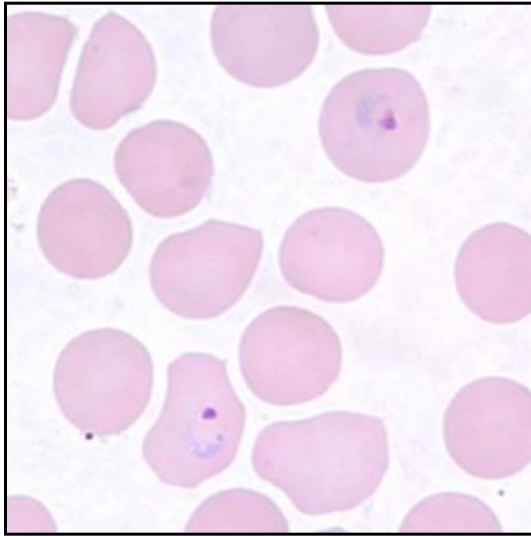

## *Plasmodium vivax*

- Infects only the reticulocytes of the blood
- Parasitemia is limited to only 2-5 % of the available cell
  - size of infected RBC's up to 2X that of a normal RBC
- All stages are found in the blood stream
- Trophozoites can be amoeboid in appearance
- Schüffners dots can be seen under the proper staining (Giemsa)

## *Plasmodium vivax*

- Splenomegaly occurs during the first few weeks of infection
  - size of spleen will return to normal if treated during the early phases
- Secondary or dormant schizogony (hypnozoites)
- Irregular periodicity followed by establishment of 48-hour cycles
- Amoeboid rings and mature schizonts with 12-24 merozoites
- Gametocytes are usually large and round

## *Plasmodium vivax* Ring Forms

- Usually thicker with a single larger chromatin dot.
- Usually one parasite per host cell, but multiples can be seen

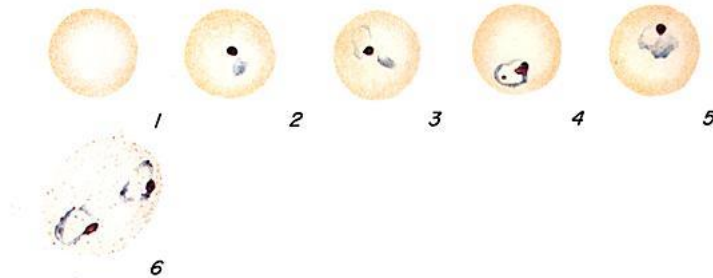

## *Plasmodium vivax* Symptomology

- First exposure: headache, photophobia, muscle aches, anorexia, nausea, and sometimes vomiting occurs before symptoms appear.
- In patients that have prior exposure, the parasites can be found in the blood stream days before symptoms appear.

## *Plasmodium vivax* Rings in thick films

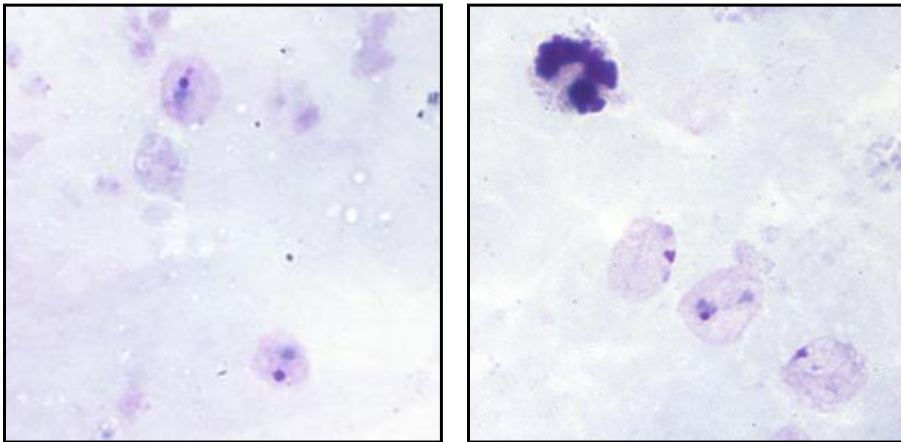

## *Plasmodium vivax*: Rings in thin films

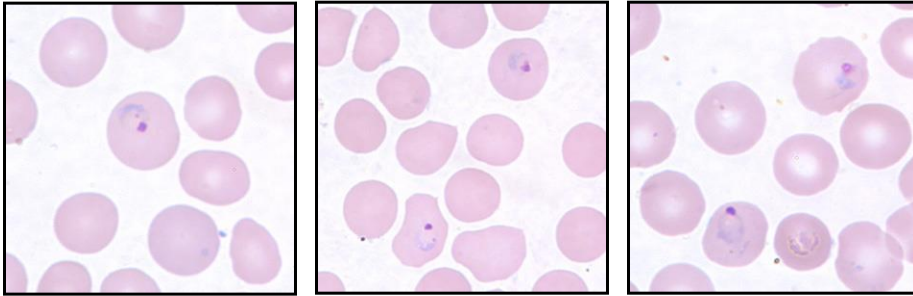

## *Plasmodium vivax* Trophozoites

- Usually amoeboid in appearance.
- Infected RBC's ( 1.5 times the size of normal RBC)
- Schüffners dots may be present.
- Band forms are present as well.(Very large with fine pigment)



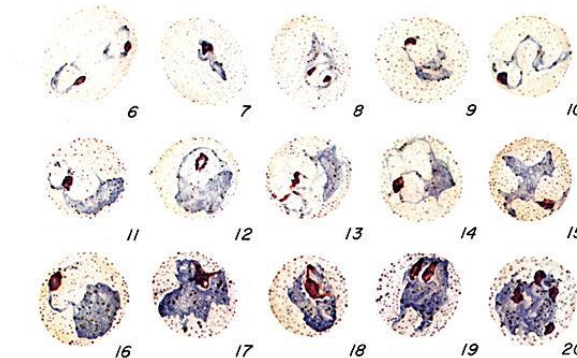

## *Plasmodium vivax* Trophozoite thick smear



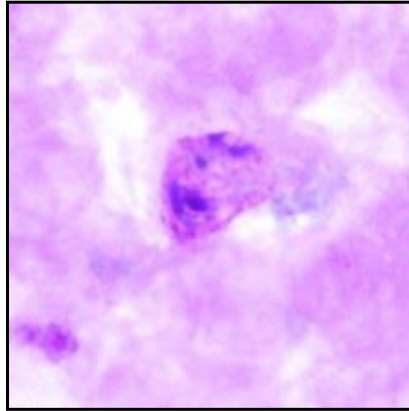

## *Plasmodium vivax* trophozoites, thin smears (Giemsa Stain)

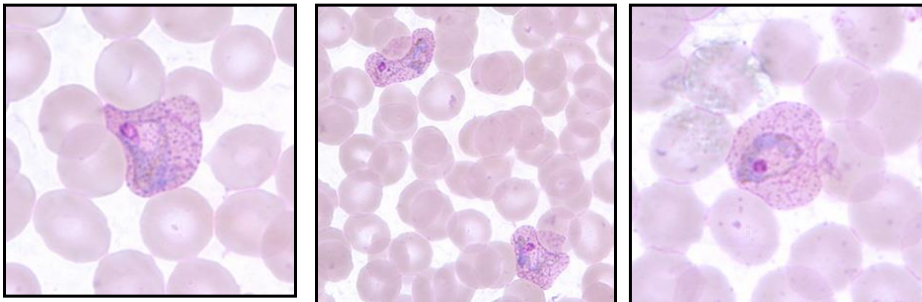

## *Plasmodium vivax* trophozoites, thin smears (Wright's Stain)

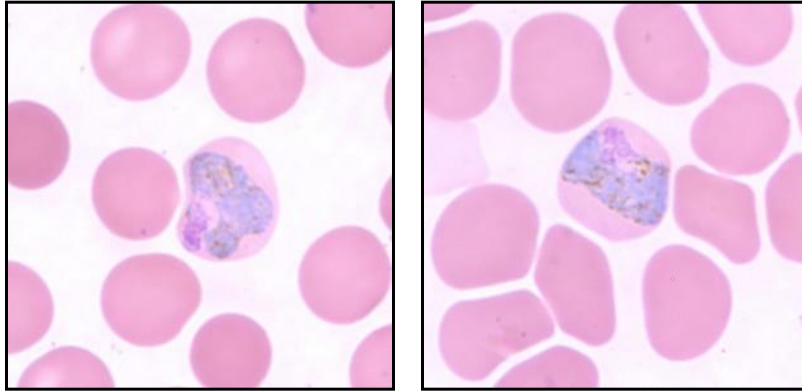

## *Plasmodium vivax* Schizonts

- >13 (16-24) merozoites
- Mature schizonts have coalesced pigment
- Infected RBCs may be enlarged
- Schüffners dots may be present



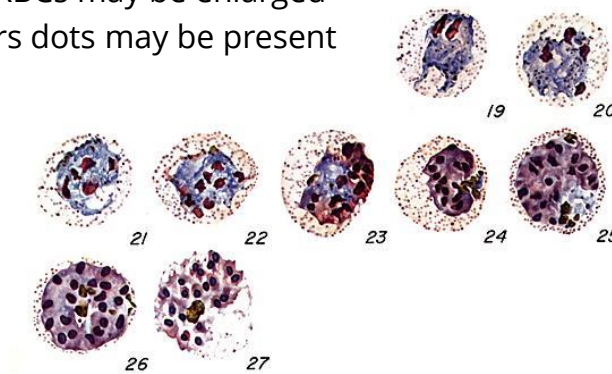

## *Plasmodium vivax* Schizonts in thick smears

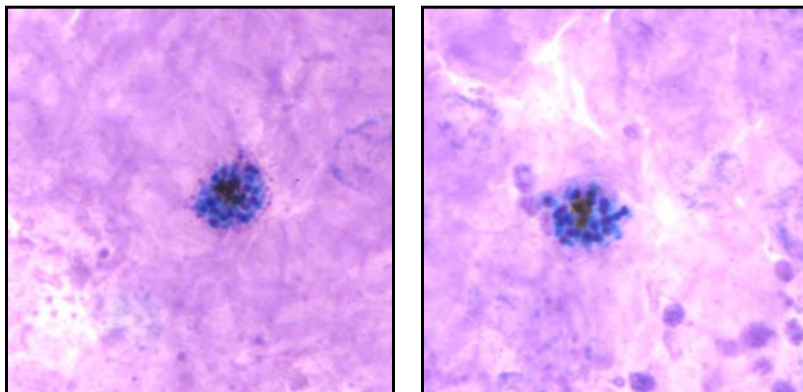

## *Plasmodium vivax*: Schizonts in thin smears

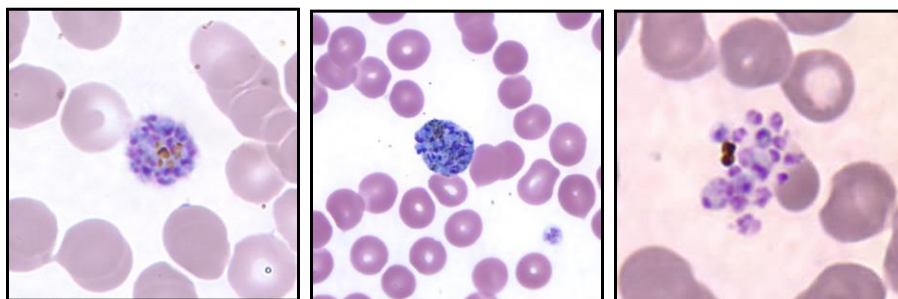

## *Plasmodium vivax* Gametocytes

- Mature gametocytes enlarged to 2x normal RBC
- Round to oval and usually fill host RBC
- Pigment is usually fine and evenly dispersed
- Schüffner's dots may be seen



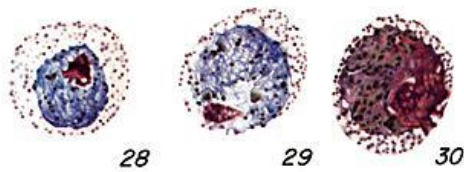

## *Plasmodium vivax* Gametocytes thick smears



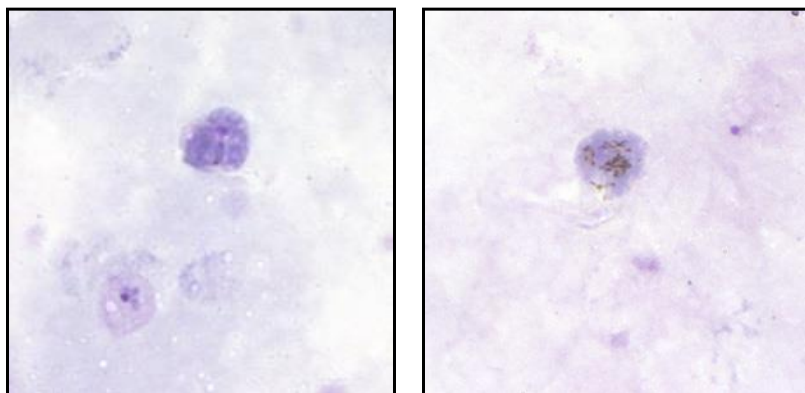

## *Plasmodium vivax* Gametocytes thin smears



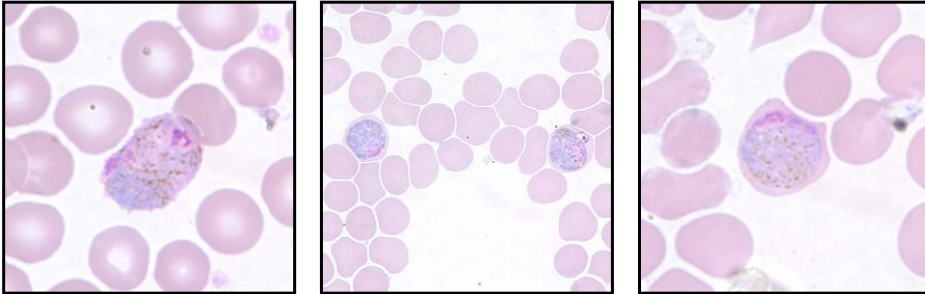

## *Plasmodium vivax* Gametocytes thin smears



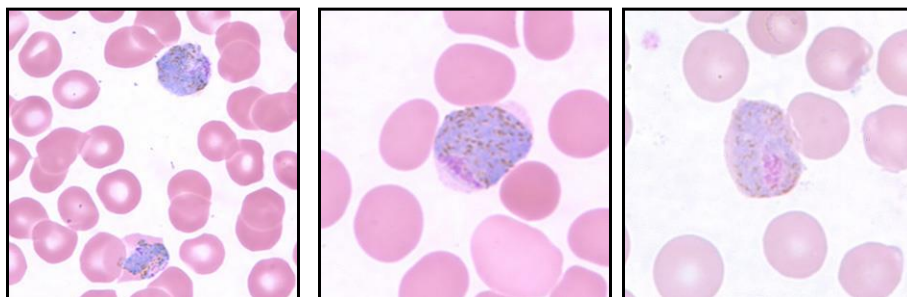

## *Plasmodium ovale*

*P. ovale* and *P. vivax* infections are similar though *P. ovale* malaria is usually less severe

- Fewer less frequent relapses usually ending with spontaneous recovery
- Only infects the reticulocytes
- In the past thought to undergo a second schizogony , but newer findings indicate that hypnozoites have not been demonstrated to do so in biologic experiments



47

## *Plasmodium ovale*

- After a few days of irregular periodicity a regular 48-hour pattern is established
- Schüffners dots present in enlarged RBC's (Young cells) from the beginning of the life cycle
- Developing rings are more amoeboid than *P. vivax* and mature schizonts contain an average of 8 merozoites
- Incubation period is similar to *P. vivax* but symptom severity is much less



48



## *Plasmodium ovale*

- Geographic range: Tropical Africa, the middle east, Papua New Guinea and Irian Jaya in Indonesia
- In southeast Asia, *P. Ovale* infections may cause benign relapsing malarias
- In both Southeast Asia and Africa two different types of *P. ovale* circulate in humans
- Human infections with variant types of *P. ovale* are associated with a higher parasitemia

## *Plasmodium ovale* Rings

- Usually thicker with a single chromatin dot (may be double)
- Often one parasite per infected RBC, but multiply-infected RBCs not uncommon
- Schüffner's dots may be present



## *Plasmodium ovale* Rings, thick smears

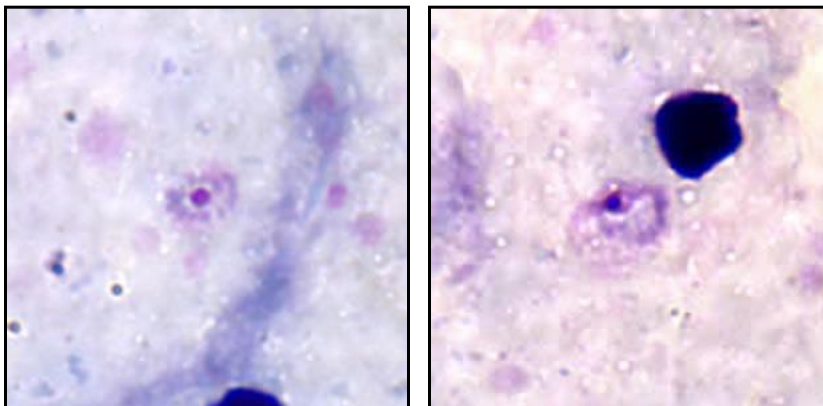

## *Plasmodium ovale* Rings, thin smears

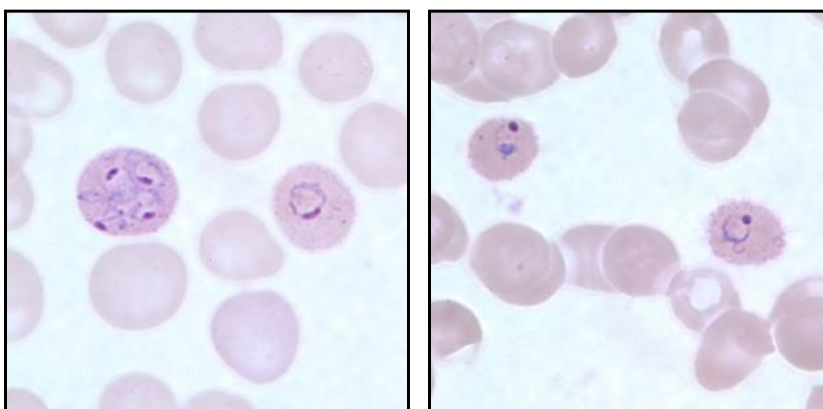

## *Plasmodium ovale* Trophozoites

- Trophozoites may start to become amoeboid, but not to the degree as *P. vivax*
- Schüffner's dots may be seen
- Enlarged, but usually not as much as with *P. vivax*
- Elongation and fimbriation common (note difference from crenation)



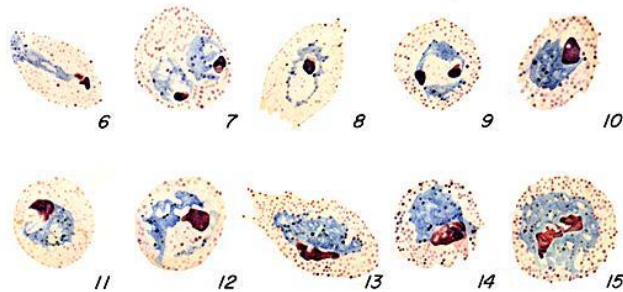

## *Plasmodium ovale* Trophozoites thick smear

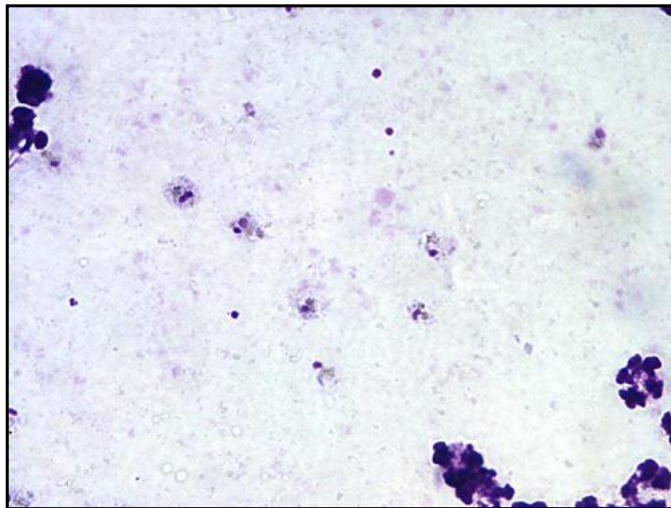

## *Plasmodium ovale* Trophozoites, thin smears

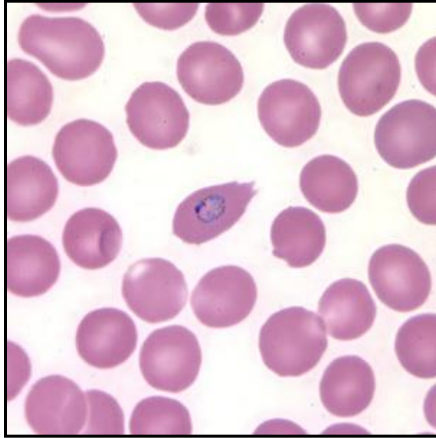

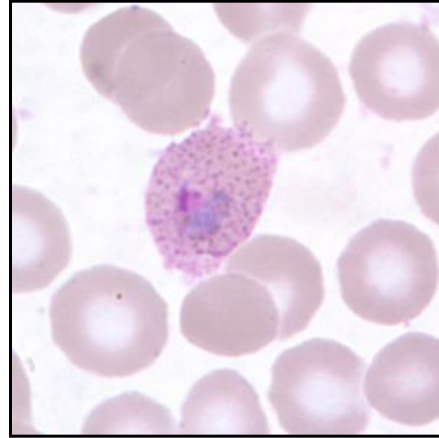

## *Plasmodium ovale* Schizonts

- Mature schizonts usually have <13 merozoites (6-16)
- Schüffner's dots may be seen
- Enlarged, but usually not as much as with *P. vivax*
- Elongation and fimbriation can occur (note difference from crenation), but may also be rounded

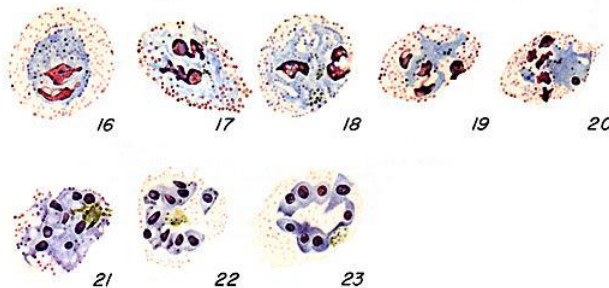

## *Plasmodium ovale* Schizonts

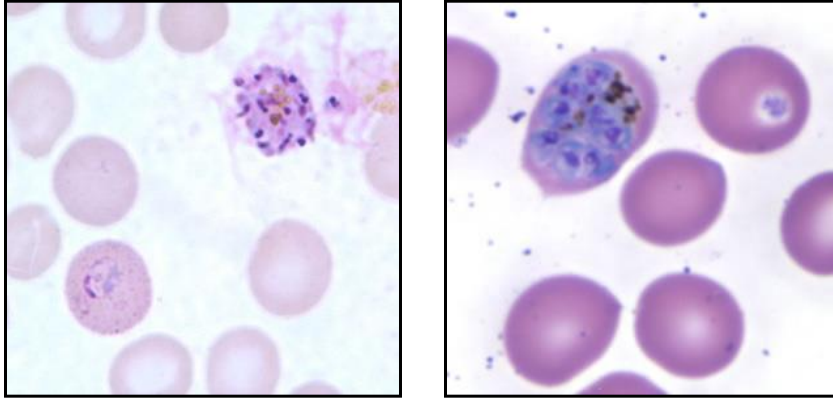

## *Plasmodium ovale* Gametocytes

- Enlarged, but not usually as big as *P. vivax* (1-1.25x normal RBC)
- Pigment usually more coarse than *P. vivax*
- Schüffner's dots may be seen
- Usually rounded (may be elongated and fimbriated, especially in immature gametocytes)



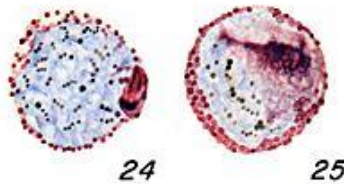

## *Plasmodium ovale* Gametocytes, thick smears



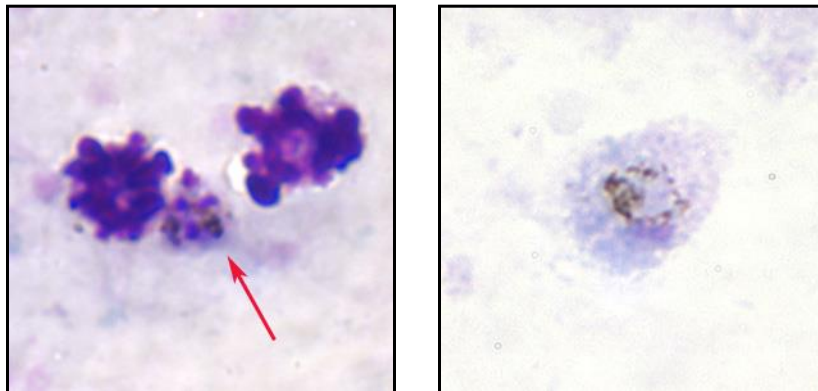

## *Plasmodium ovale* Gametocytes, thin smears



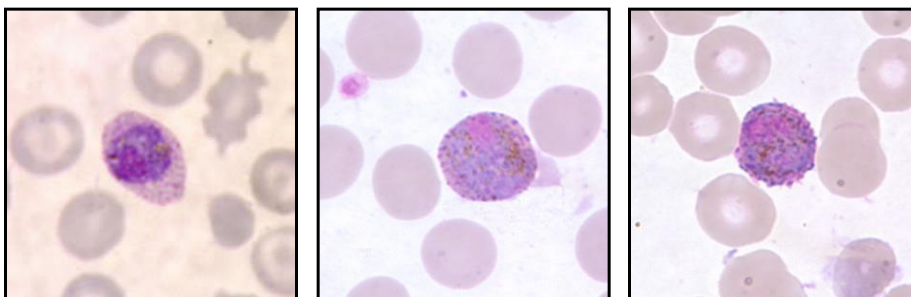

## Crenation ( not fimbriation)



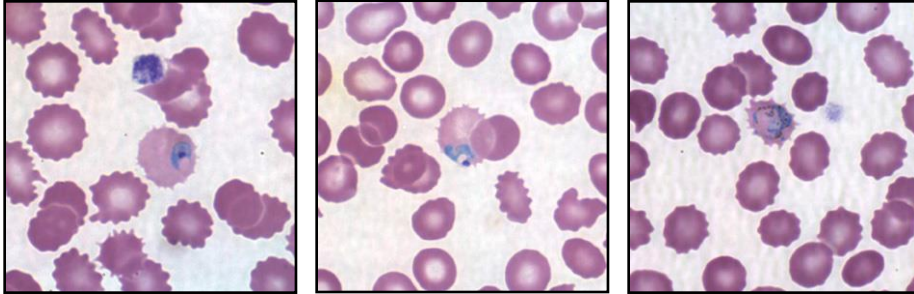

## *Plasmodium malariae*

- Quartan malaria
- Invades primarily older cells
- Incubation period between infection and symptoms is much longer than *p.vivax/ovale* (27-40 days)
- Regular periodicity of 72 hours from the beginning with more severe paroxysms including a longer cold stage and more severe symptoms during the hot stage

## *Plasmodium malariae*

- No true stippling
- RBC's may have fimbriated edges
- Developing rings tend to demonstrate band forms
- Mature schizonts contain an average of 6-12 merozoites
- Infected RBC's tend to be normal to small (old RBC's)

## Pathogenesis and spectrum of disease

- Proteinuria is common and associated with clinical signs of nephrotic syndrome
- Deposits of antigen antibody complexes within the glomeruli
  - Glomerulonephritis is the most common lesion seen in quartan malaria
- Chronic glomerulonephritis associated with *P. malariae* is usually not reversible with therapy
  - Genetic and environmental factors may play a role in disease as well

## *Plasmodium malariae* Rings

- Rings usually small
- Often one, sometimes two, chromatin dots
- May see 'bird's eye' forms



## *Plasmodium malariae* Rings, thick smear

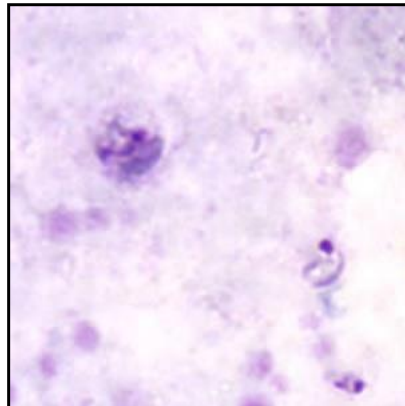

## *Plasmodium malariae* Rings, thin smear

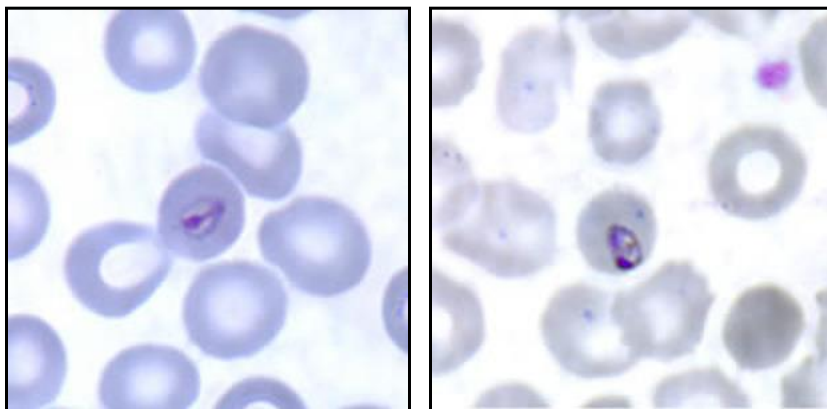

## *Plasmodium malariae* Trophozoites

- Elongate as they develop.
- May see 'basket' or 'band' forms.



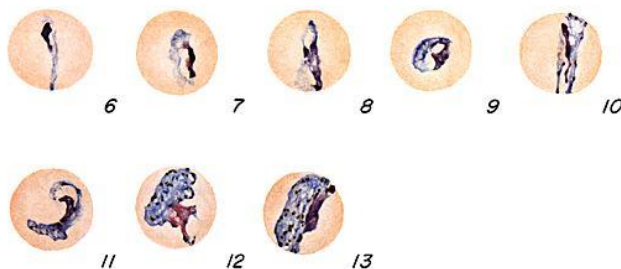

## *Plasmodium malariae* Trophozoites, thick smear



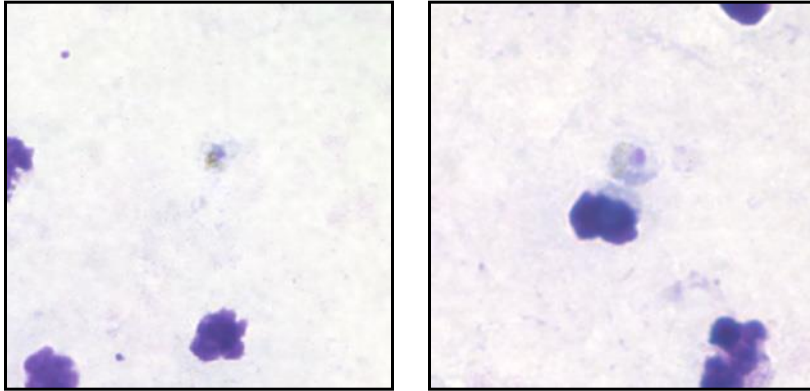

## *Plasmodium malariae* Trophozoites, thin smears (band forms)



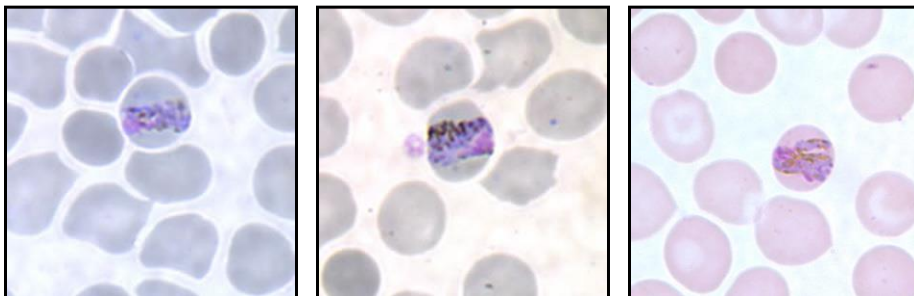

## Band Forms *P. malariae* vs *P. vivax*



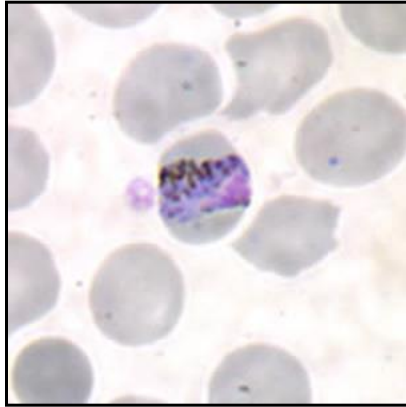

*P. malariae*



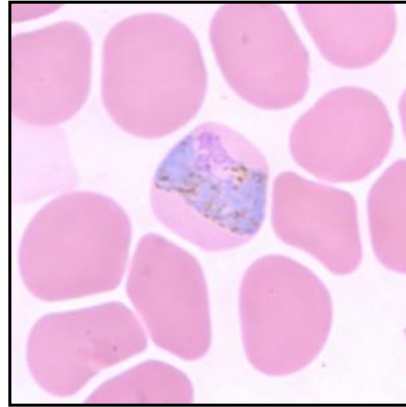

*P. vivax*

## *Plasmodium malariae* Schizonts

- Mature schizonts have 6-12 merozoites
- Often in rosette-shaped patterns
- Pigment usually coalesced and centrally-located
- May be smaller than host RBC



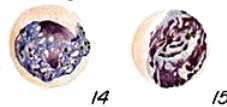

14 15

16 17 18 19 20

21 22

## *Plasmodium malariae* Schizonts, thick smears



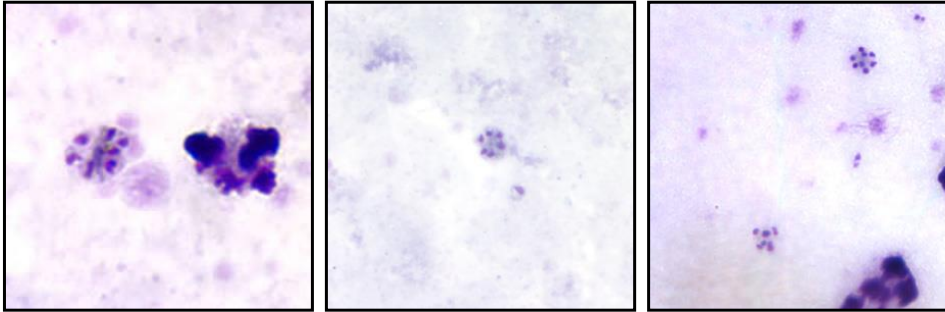

## *Plasmodium malariae* Schizonts, thin smears



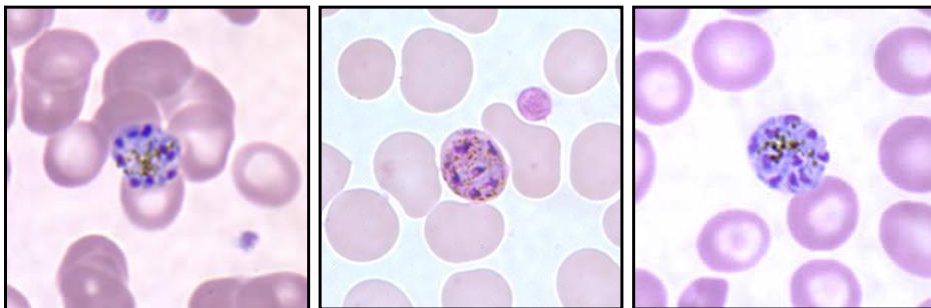

## Nucleated Red Blood Cells (not Schizonts)

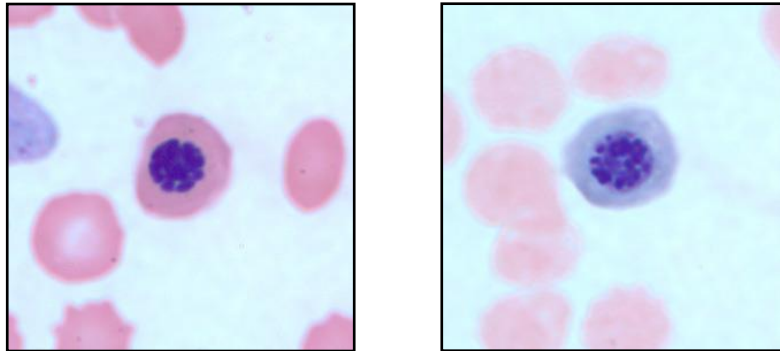

## *Plasmodium malariae* Gametocytes

- Round in shape
- May be smaller than normal RBC
- Pigment usually coarse



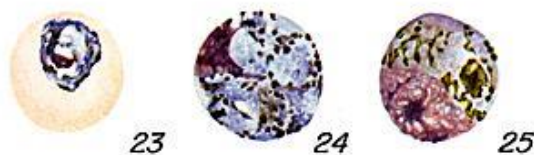

## *Plasmodium malariae* Gametocytes, thick smear



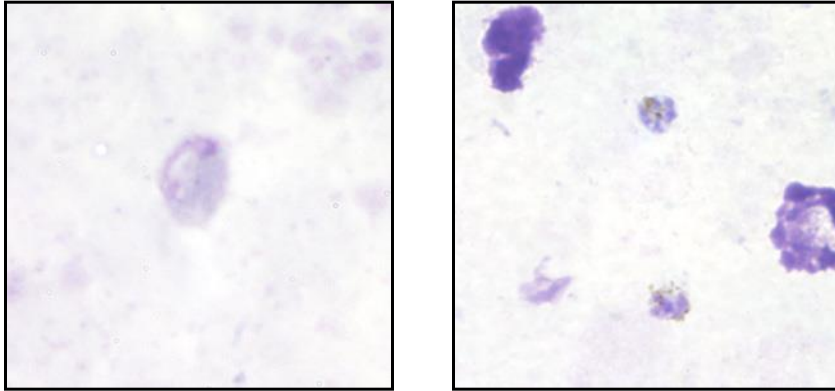

## *Plasmodium malariae* Gametocytes, thin smears



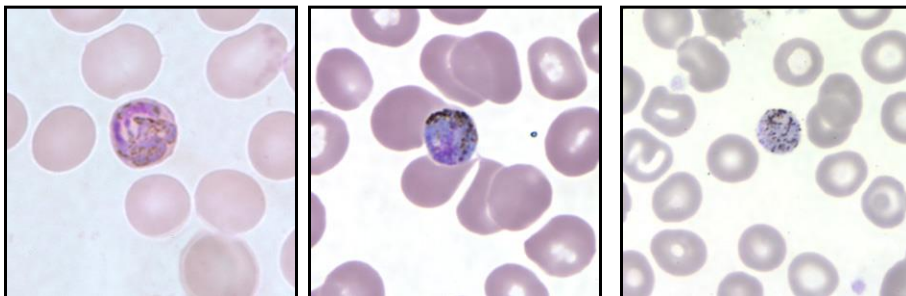

## *Plasmodium knowlesi*

- Simian malariae, the fifth human malaria
- Is prevalent among Crab-eating macaques (monkey)
- *P. knowlesi* infection should be considered in patients with travel history to forested areas of southeast Asia especially if:
  - *P. malariae* is diagnosed
  - Unusual forms are seen upon microscopy
  - Mixed infection with *P. falciparum*/ *P. malariae* is diagnosed
- Disease is potentially fatal



79

## *Plasmodium knowlesi*

- Regular 24-hour cycle
- Invades all ages of RBC's
- Detection of mixed infections can be quite difficult
- No true stippling
- Multiple rings per RBC, band forms and mature schizonts with 16 merozoites.

80

## *Plasmodium knowlesi* Ring stages

- Early stages resemble *Plasmodium falciparum*
- Multiple rings per infected RBC



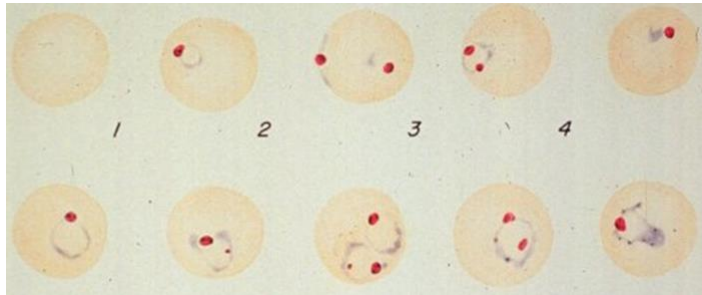

## *Plasmodium Knowlesi* Ring forms thin smears

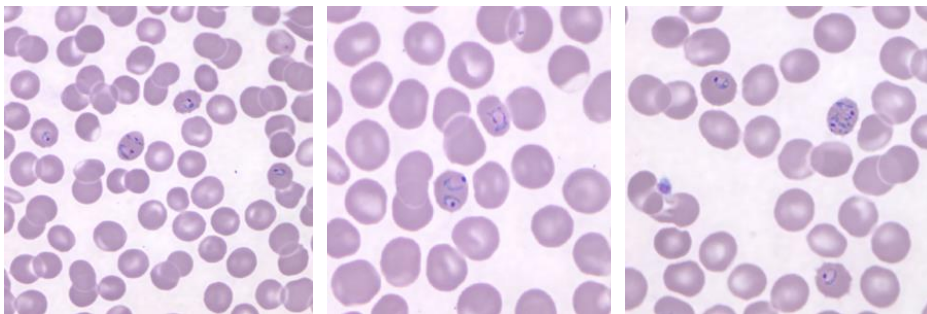

## *Plasmodium knowlesi* trophozoites

- Developing trophozoites resemble *P. malariae*
- Vacuole is lost during maturation
- Parasite becomes smaller and more compact
- Stippling "Sinton and Mulligan's"



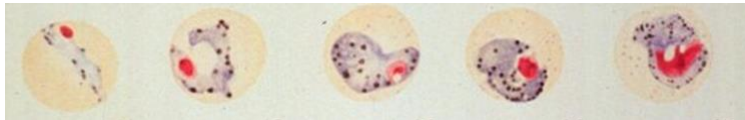

## *Plasmodium knowlesi* trophozoites, thin smear



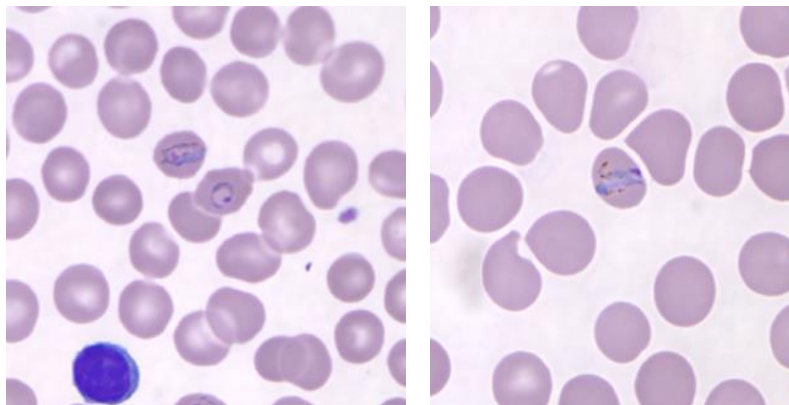

## *Plasmodium knowlesi* Gametocytes



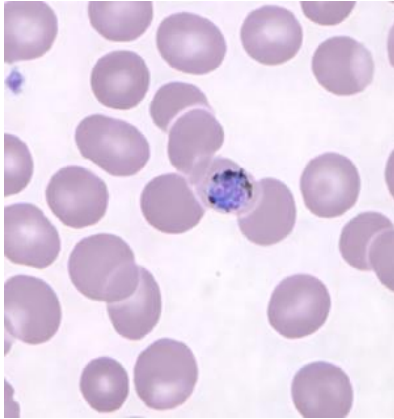

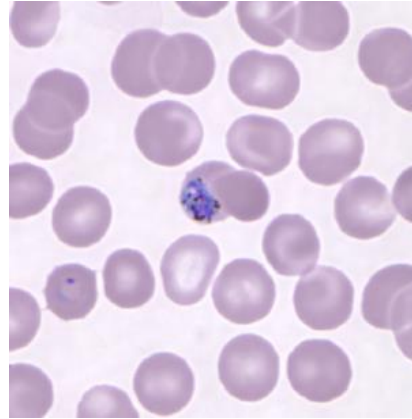

## *Plasmodium knowlesi* Schizonts



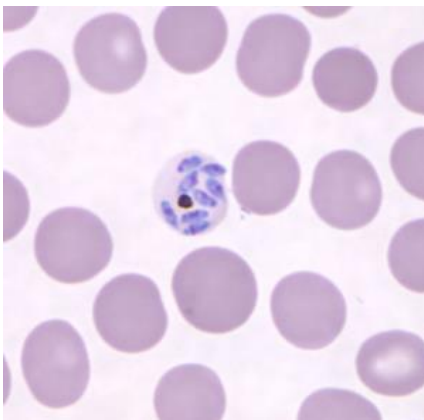

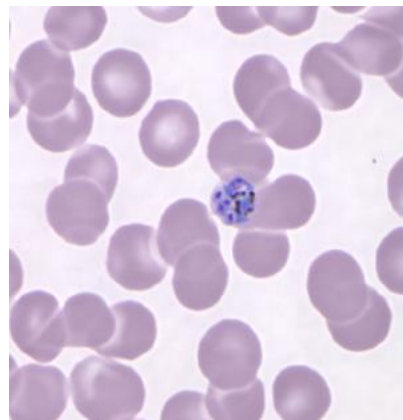

## *Babesia species*

- Includes about 100 species transmitted by deer ticks of the genus *Ixodes*
- Worldwide distribution
- 2 species cause the most human infections.
  - *Babesia microti* is the cause of most human infections in the United States.
  - *Babesia divergens* tends to be more common in Europe and often found in splenectomized patients
- Several outbreaks in humans have been recorded in the Northeastern United States
- Life cycle is similar to *plasmodium* species, no exoerythrocytic stage has been described



87

## *Babesia species* Pathogenesis

- *Babesia* is clinically similar to malaria with symptoms including high fever, myalgias, malaise, fatigue, hepatosplenomegaly, and anemia
- Cases of *Babesia* in the US usually occur in nonsplenectomized individuals with mild symptoms
- Mild cases can resolve spontaneously while more serious cases require drug therapy



88

## *Babesia species*

- Sporozoites injected by the bite of an infected tick invade erythrocytes directly
- Trophozoites reproduce by binary fission rather than schizogony
- Trophozoites can mimic the rings seen with *P. falciparum* , however there are differences that will help differentiate the two parasites
- Species level Identification by PCR



89

## *Babesia species*

- Extraerythrocytic and intraerythrocytic forms may be found
- Morphologically resemble ring forms of *Plasmodium* spp
- Erythrocytic forms may be pyriform, oval, or round, and often are ameboid or vacuolated
- More than one parasite can be found in a single RBC



90

## Life Cycle of *Babesia* species



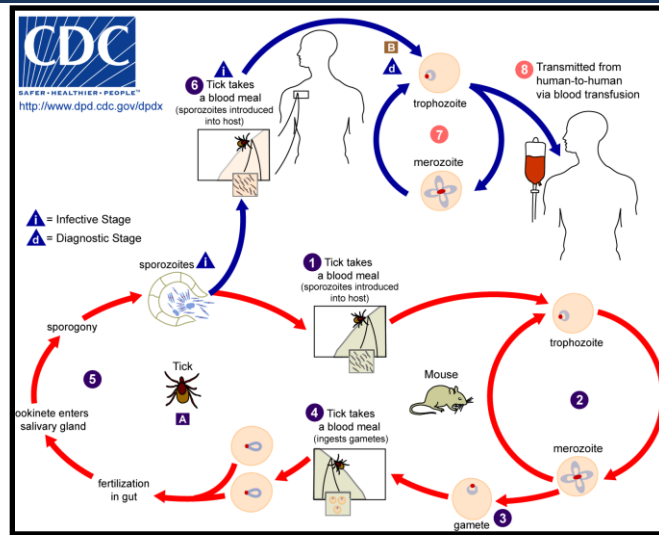

## *Babesia* species

- Pigment is **not** present in the organisms
- There is no enlargement of the RBC
- No gametocytes are found in human infections
- In some species, tetrads are formed as a result of fission

## *Babesia species*

- *Babesia* trophozoites range from 1 to 5  $\mu\text{m}$ ; the smallest are smaller than *P. falciparum* rings
- Ring forms outside of the RBC's
- 2 to 3 rings per RBC common
- Ring forms are more pleomorphic and range with size even within an RBC
- Diagnostic tetrads Maltese Cross may be present.

## *Babesia species in thick smears*



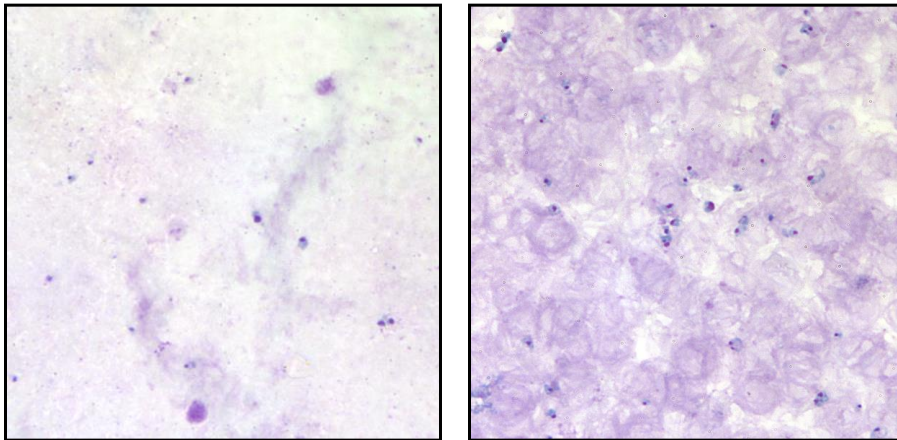

## *Babesia* in thin smears

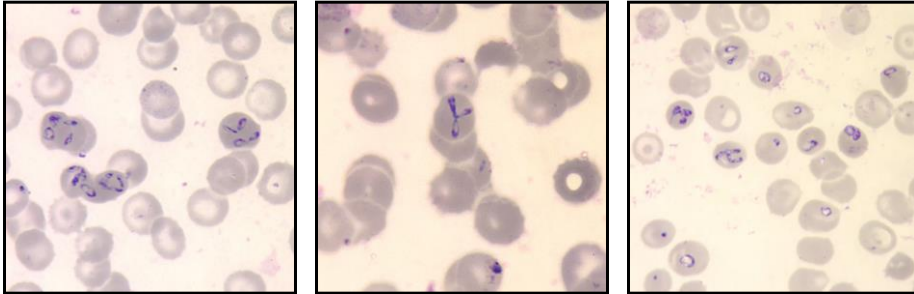

## *Babesia* in thin smears

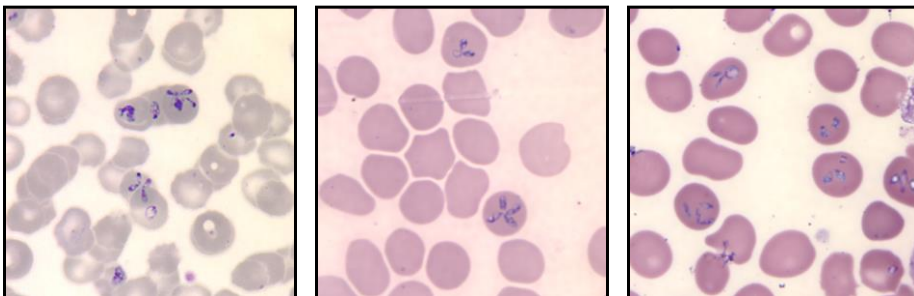

## *Plasmodium falciparum* vs *Babesia* Thick Smears

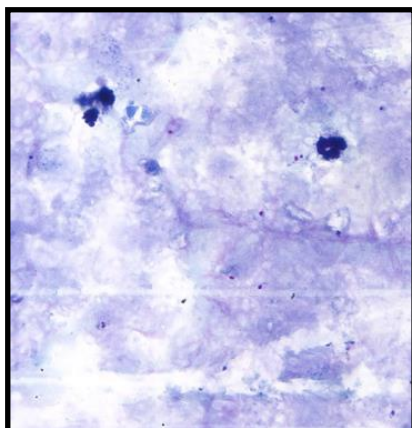

*Plasmodium falciparum*

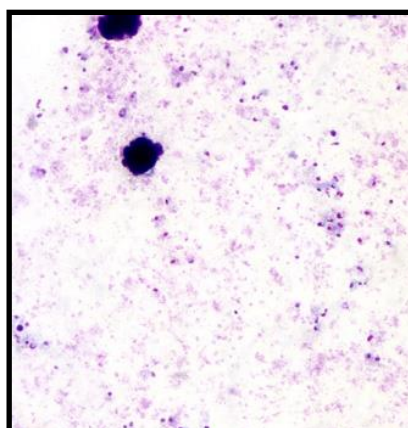

*Babesia microti*

## *Plasmodium falciparum* vs *Babesia* Thin smears



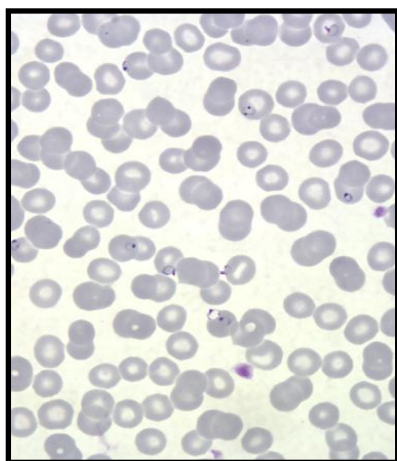

*Plasmodium falciparum*



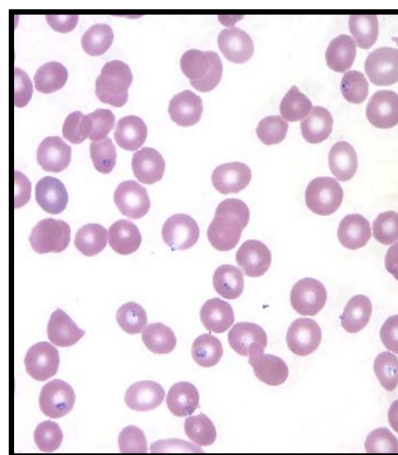

*Babesia microti*

## Quantification of Parasites

- In some cases, quantification of parasites yields clinically useful information. Malaria parasites can be quantified against blood elements such as RBC's or WBC's.
- To quantify malaria parasites against RBC: count infected RBC's among 500-2,000 RBCs on the thin smear and express the results as % parasitemia.

$$\% \text{ parasitemia} = (\text{Infected RBC's} / \text{Total RBC's}) \times 100$$



99

## Thank You

To receive a certificate of completion, please complete the post-course examination.

Questions? Please email [LabTraining.Health@tn.gov](mailto:LabTraining.Health@tn.gov)



100

## References

- Centers for Disease Control DPD Diagnostic Procedures  
<http://www.cdc.gov/dpdx/diagnosticProcedures/blood/index.html>. Electronic access 12/21/2015
- Centers for Disease Control DPD Diagnostic Image Gallery <http://www.cdc.gov/dpdx/malaria/gallery.html>.  
 Electronic access 1/13/2016
- Craig, A. G., Khairul, M. F., Patil, P. R., (2011). Cytoadherence and Severe Malaria. *Malaysian Journal of Medical Science*, 19(2) 5-18
- Diagne, N., Rogier, C., Sokhna, C., Tall, A., Fontenille, D., Roussillon, C., . . . Trape, J. F., (2000) Increased Susceptibility to Malaria during the Early Postpartum Period. *The New England Journal of Medicine*, 343(10) 598-603
- Garcia, L.S., (2007). *Diagnostic Medical Parasitology*. Washington, DC: American Society for Microbiology
- Jongwutiwes, S., Putaporntip, C., Iwasaki, T., Sata, T., & Kanbara, H., (2004). Naturally Acquired *Plasmodium knowlesi* Malaria in Human, Thailand. *Emerging Infectious Diseases*, 10(12) 2211- 2213
- Tennessee Department of Health Laboratory Services Parasitology manual. *Blood Parasites Procedures*. Pages (23-26)
- Tile, P.M., (2014) . *Bailey & Scott's: Diagnostic Microbiology*. Brookings, SD: Elsevier
- World Health Organization. World Malaria Report 2020 [https://cdn.who.int/media/docs/default-source/malaria/world-malaria-reports/9789240015791-double-page-view.pdf?sfvrsn=2c24349d\\_10](https://cdn.who.int/media/docs/default-source/malaria/world-malaria-reports/9789240015791-double-page-view.pdf?sfvrsn=2c24349d_10)  
 Electronic access 07/13/2021

